Avitus® Bone Harvester DISTAL FEMUR HARVEST



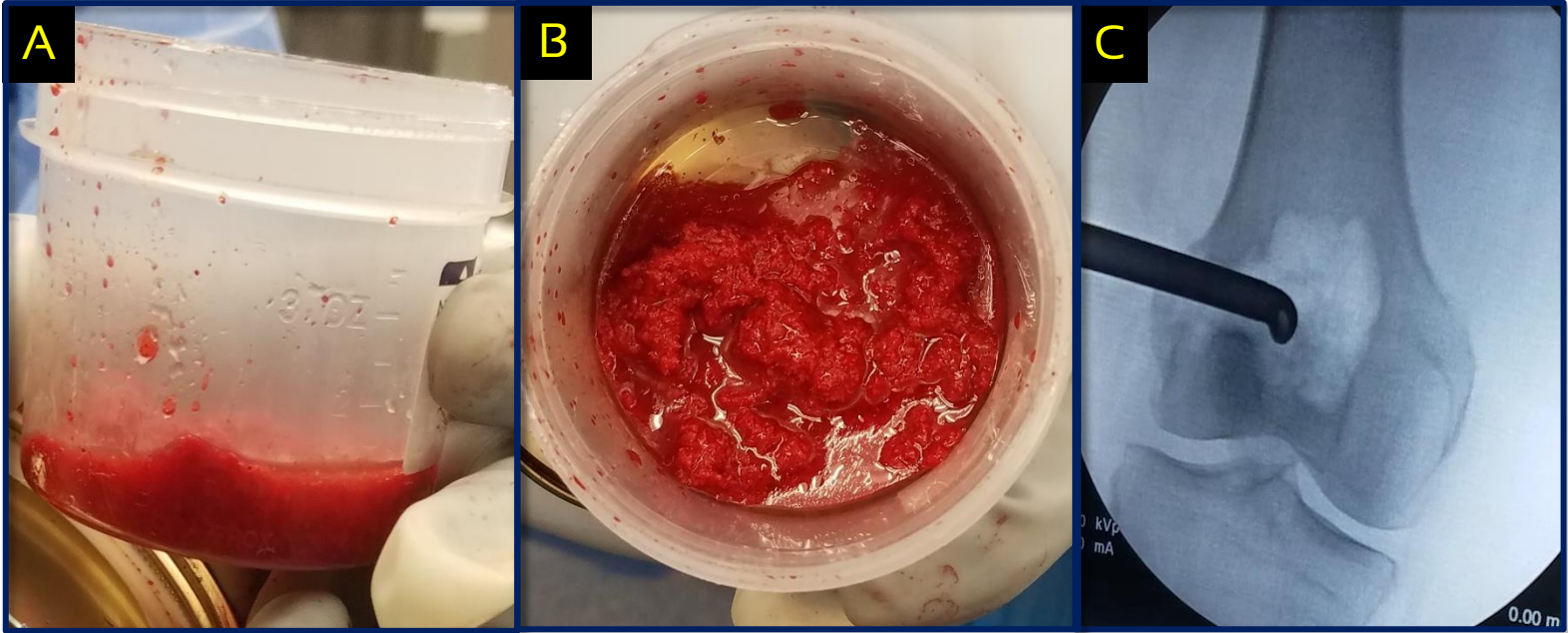

- 7 minutes harvest time
- 28 CC's of gold-standard cancellous bone
- 10 CC's of gold-standard bone marrow captured
- Graft was successfully used for Humerus Non-Union

A) Avitus® gold standard cancellous bone and marrow in collection cup
B) Top view of contents collected
C) Radiograph of Avitus® Bone Harvester in distal femur during harvest

